Fascial Plane Blocks





Fascial Plane Nerve Blocks

I. Benefits

- A. Provides regional anesthesia options
- B. Can be done for outpatients
- C. Coagulation status not an issue
- D. Catheters are an option
- E. Lacks the side effects of epidurals
 - i. Hypotension
 - ii. Advanced post-op nursing care

I. Absolute Contraindications

- A. Patient refusal
- B. Allergy
- C. Infection at injection site

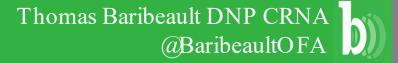

Baribeault

- I. "Fascial plane blocks are regional anesthesia techniques in which the space ("plane") between two discrete fascial layers is the target of needle insertion and injection"
 - A. "Fascial plane blocks are regional anesthesia techniques in which local anesthetic is injected into the space ("plane") between two layers of fascia rather than attempting to locate a specific nerve or plexus"

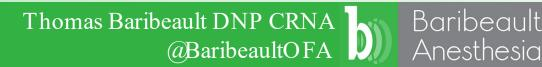

- I. "Analgesia is primarily achieved by local anesthetic spread to nerves traveling within this plane and adjacent tissues"
 - A. "The main aim is to produce conduction block of nerves that traverse fascial planes and compartments. Local anesthetic reaches these nerves, which may be relatively distant from the injection site, by a combination of bulk flow (particle movement along a pressure gradient) and diffusion (solute dispersion along a concentration gradient). There may also be a secondary effect resulting from systemic absorption of local anesthetic."

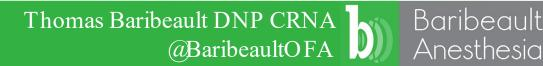

- I. "Fascia is a sheath, a sheet, or any other dissectible aggregations of connective tissue that attach, enclose, and separate muscles and other internal organs"
 - A. "Fascia can be classified as superficial, deep, or visceral"
 - B. "Deep fascia is the denser layer that invests musculoskeletal structures, and is most pertinent to the performance of FPBs"
 - C. "Fascia is permeable to molecules in aqueous solution"
 - D. "The exact composition and thickness of fascia varies depending on its location and function"
 - E. "The demarcations between fascial entities are not always clear-cut"
 - i. "It is not unusual to see multiple fascial separations open up during ultrasound-guided hydro dissection"

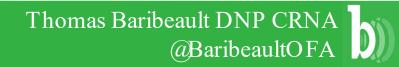



I. Somatic pain – Musculoskeletal

- A. Pain nerves
- B. Motor nerves
- II. Visceral pain Internal organs
 - A. Shares pathway with sympathetic nerve fibers
 - i. Not transmitted by sympathetic nerve fibers
 - B. Paravertebral space

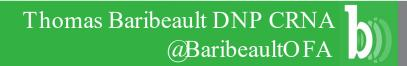



Standardizing nomenclature in regional anesthesia: an ASRA-ESRA Delphi consensus study of abdominal wall, paraspinal, and chest wall blocks

I. Paraspinal

- A. Erector Spinae Plane
 - i. Cervical, thoracic, lumber, and sacral
- B. Paravertebral
- C. Intertransverse process
- D. Retrolaminar
- II. Thoracic
 - A. Interpectoral Plane/Pectoserratus Plane
 - B. Serratus Anterior Plane
 - i. Superficial and Deep
 - C. Parasternal Intercostal Plane
 - i. Superficial and Deep

I. Abdominal

- A. Transversus Abdominal Plane
 - i. Unspecified, Midaxillary, Subcostal
- B. Ilioinguinal Iliohypogastric
- C. Transversalis Fascia Plane
- D. Rectus Sheath
- E. Quadratus Lumborum
 - i. Anterior, Lateral, Posterior
- F. Rhomboid Intercostal Plane



Standardizing Nomenclature

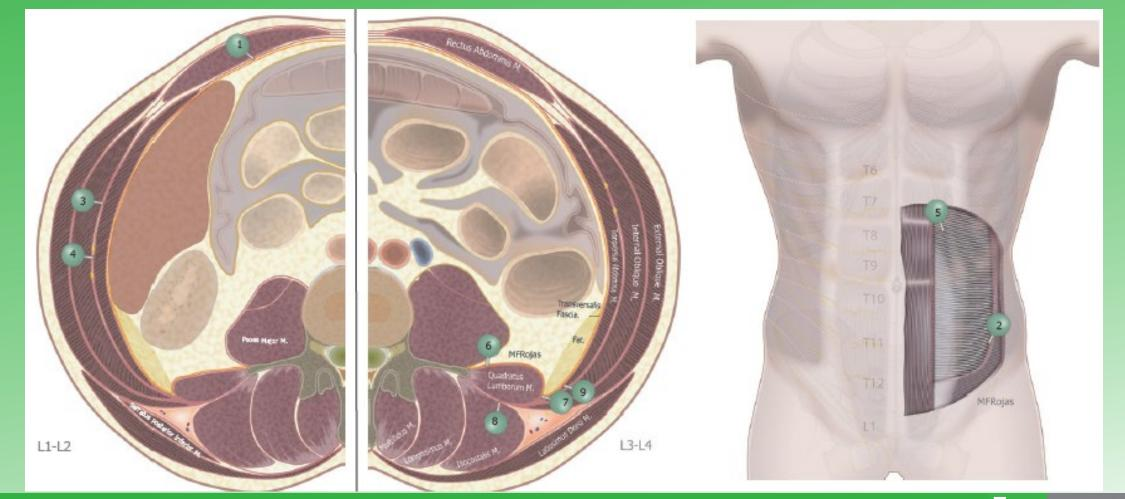

http://dx.doi.org/10.1136/rapm-2020-102451



Standardizing Nomenclature

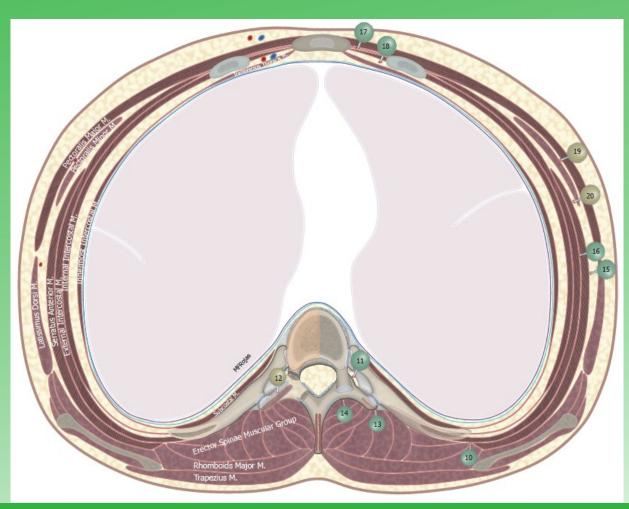

http://dx.doi.org/10.1136/rapm-2020-102451

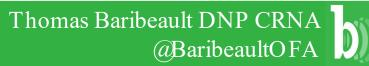



Truncal Nerve Anatomy

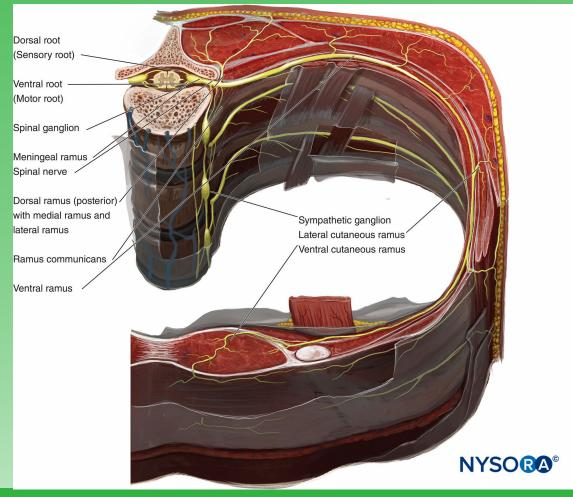



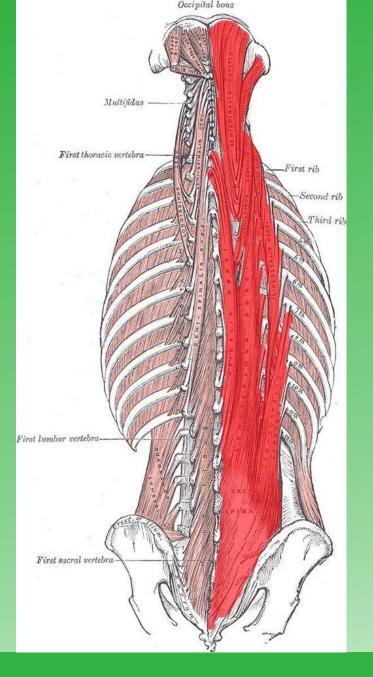

Erector Spinae

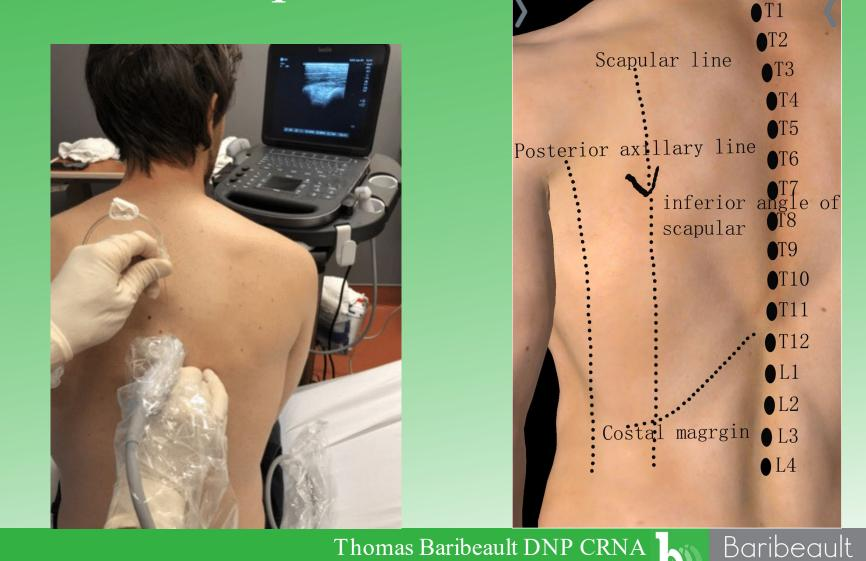

Thomas Baribeault DNP CRNA @BaribeaultOFA ●C7

Erector Spinae indications

I. Thoracic

A. T1

- i. Cervical Spine
- ii. Upper Limb

B. T3-T5

- i. Breast
- ii. Heart/Lung
- iii. Thoracic Spine

C. T7

- i. Lap Chole
- ii. Lap Gastric Bypass
- iii. Liver Resection

A. T10

- i. Colon
- ii. Nephrectomy
- I. Lumber
 - A. L1
 - i. Lumbar spine
 - ii. Hip

II. Sacral

- A. S1
 - i. Hysterectomy/hysteroscopy
 - ii. Rectal



Erector Spinae indications

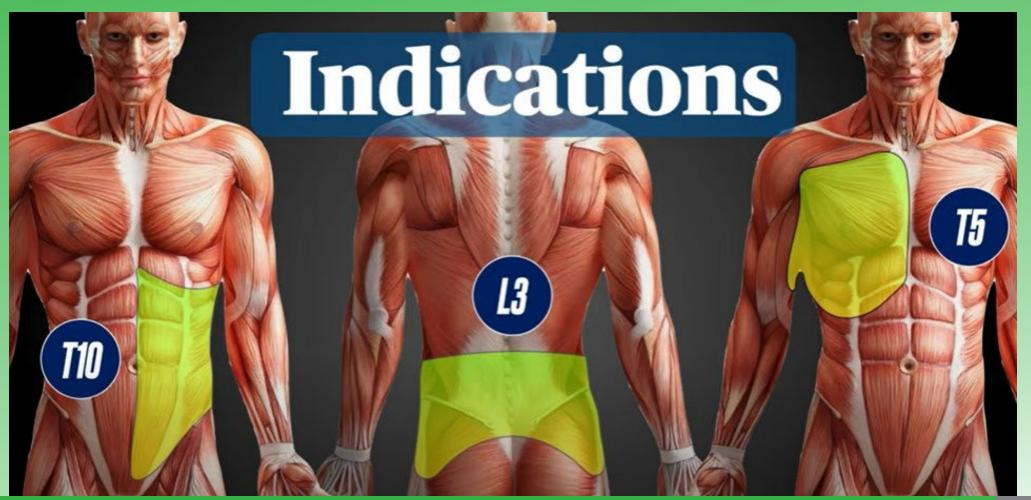



Erector Spinae

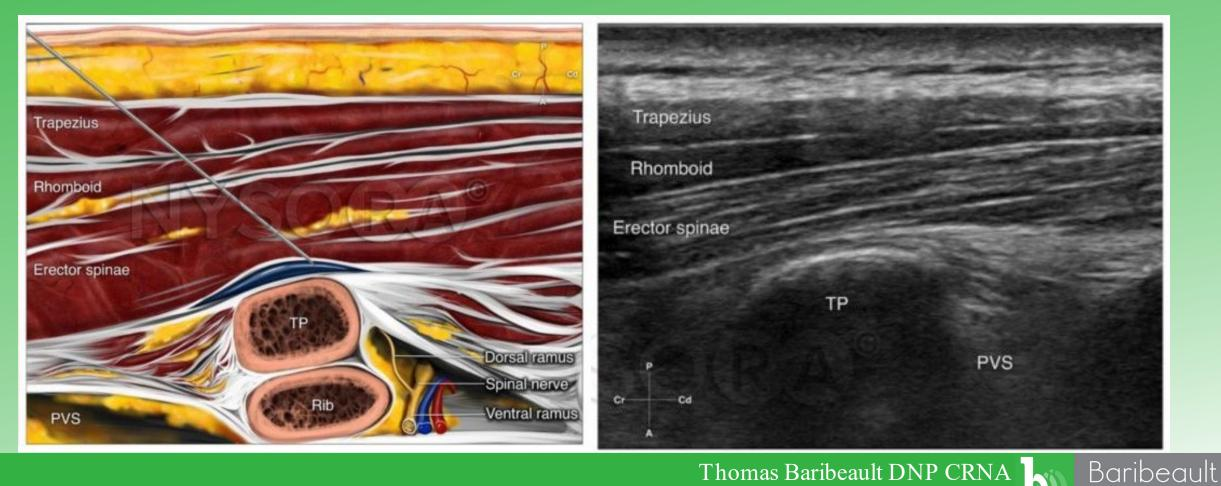

Thomas Baribeault DNP CRNA @BaribeaultOFA

Thoracic

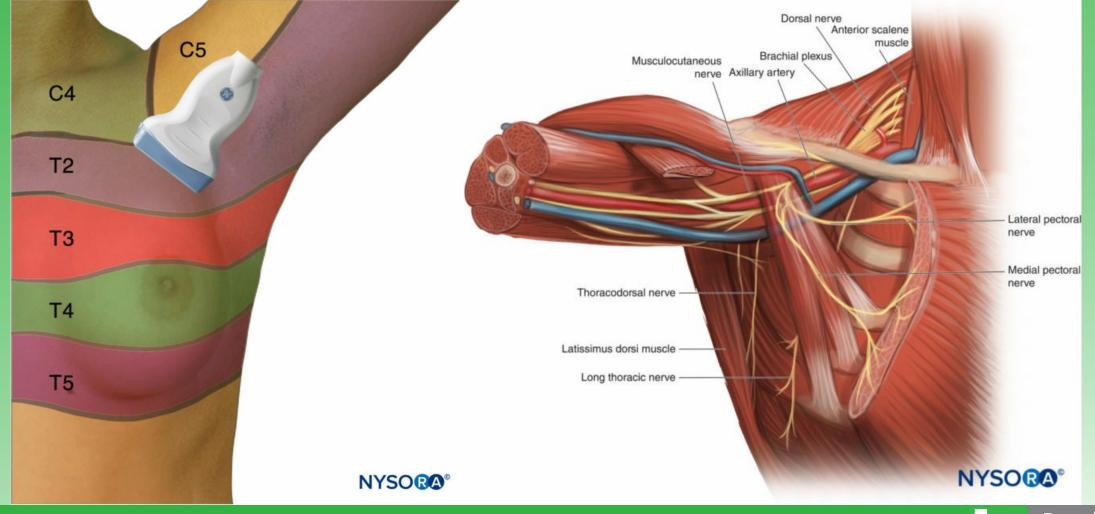



Interpectoral/Pectoserratus Blocks

I. Interpectoral Plane

- A. Injection between Pec Major and Minor
- B. Medial and Lateral Pectoral nerves
- C. Innervation to pectoral muscles

II. Pectoserratus Plane

- A. Injection between Pec Minor and Serratus Anterior
- B. Thoracic intercostal nerves T2-T5
- C. Skin and breast tissue
- D. Does not cover sternum
- E. Does not extend laterally beyond anterior axillary line
- F. Does not extend below inframammary fold

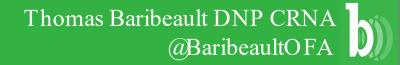

Baribeault

Interpectoral/Pectoserratus Blocks

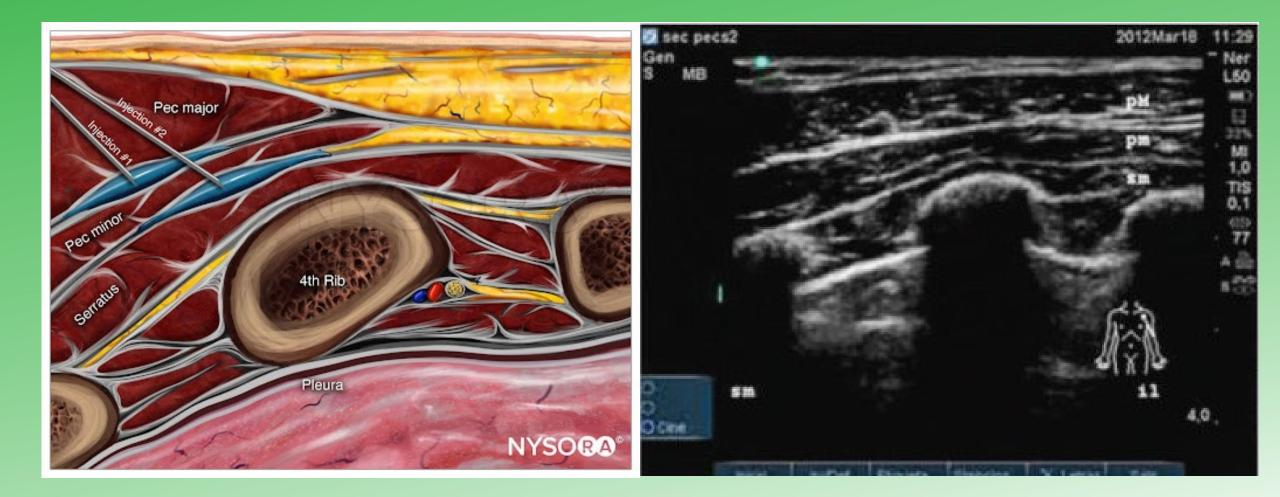

Thomas Baribeault DNP CRNA @BaribeaultOFA Baribeault

Serratus Anterior Block

I. Superficial or Deep

- A. Between Latissimus Dorsi and Serratus Anterior
- B. Below Serratus Anterior

II. Coverage

- A. Intercostal Nerves T3-T9
- B. Intercostal Brachial Nerve
- C. Long Thoracic Nerve
 - . Winged Scapula
- D. Thoracodorsal nerve

I. Indications

- A. Chest tube or drain
- B. Anterior Rib fractures
- C. Thoracotomy
- D. Won't cover sternum

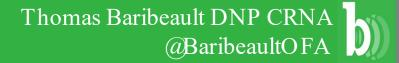



Serratus Plane Block

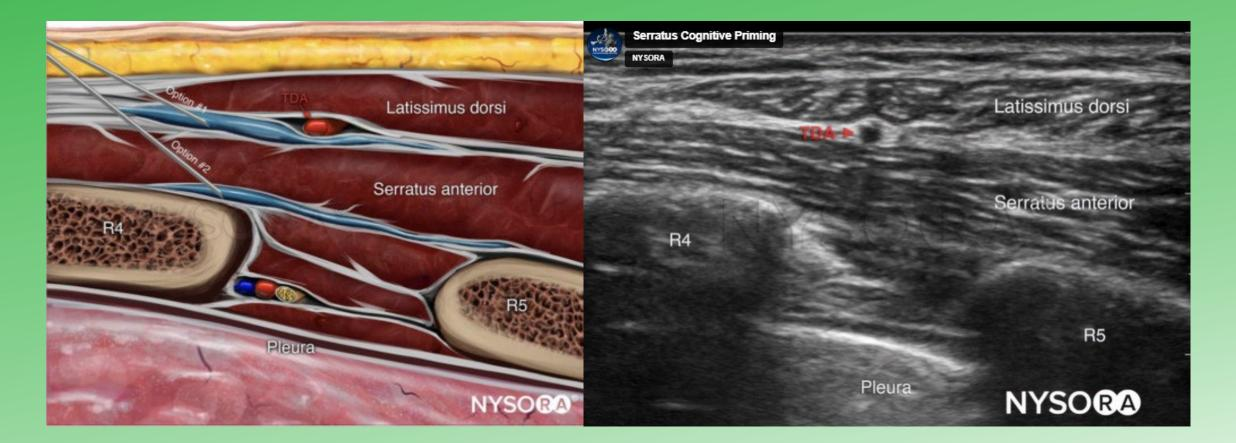



Baribeault

Parasternal Intercostal Nerve Block

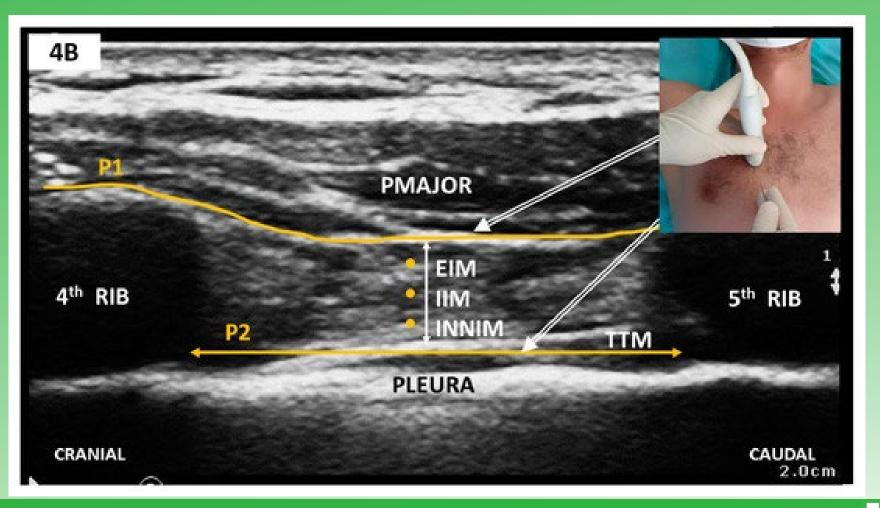



Anterior Blocks of the Abdomen

I. Midaxillary TAP
II. Subcostal TAP
III. Rectus Sheath
IV. External oblique
Intercostal Block

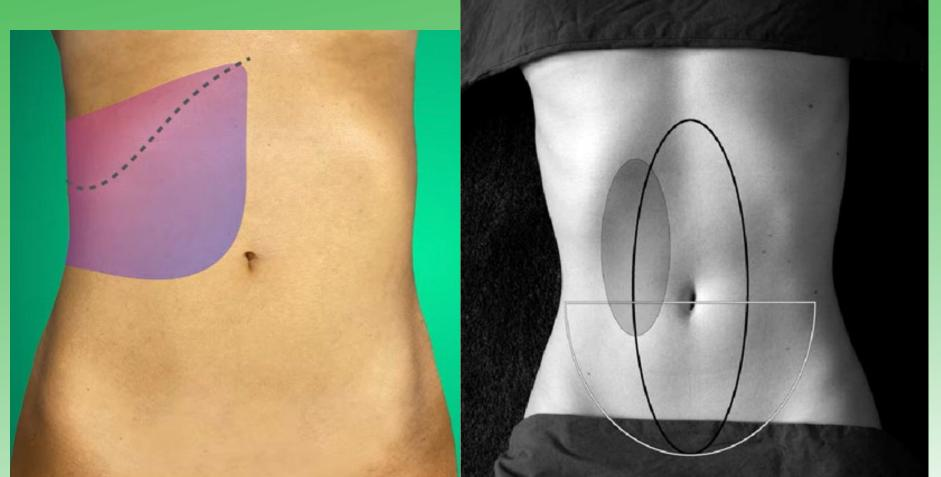



TAP Blocks

I. Subcostal/MidaxillaryA. T7-10B. T10-T12

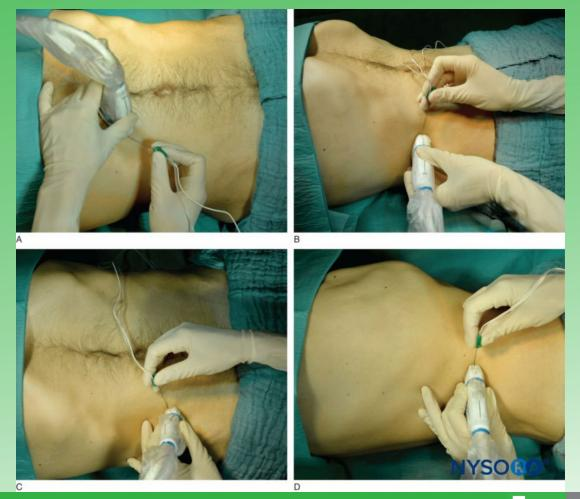



Subcostal TAP Blocks

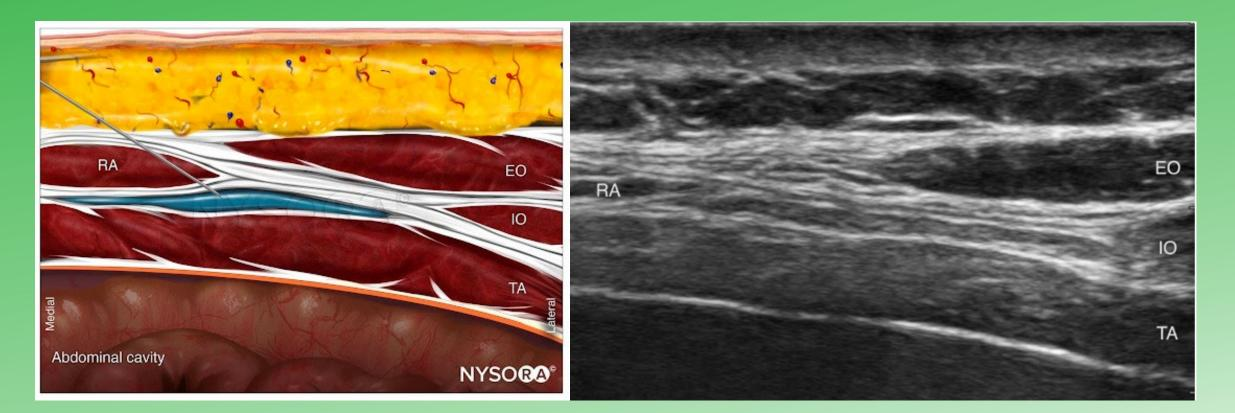





Midaxillary TAP Block

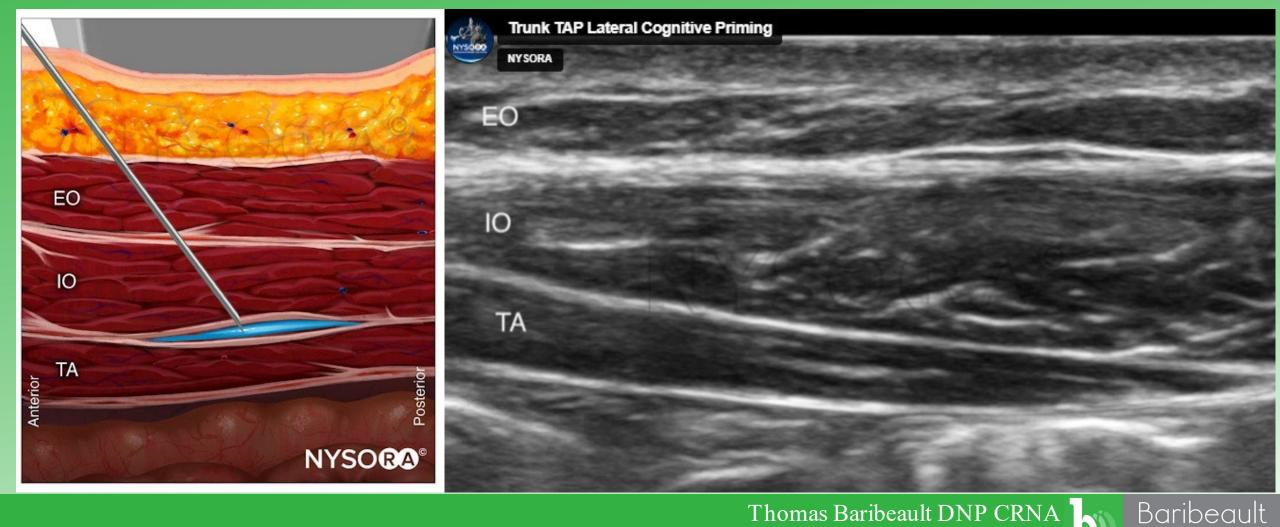

Thomas Baribeault DNP CRNA @BaribeaultOFA

Rectus Sheath

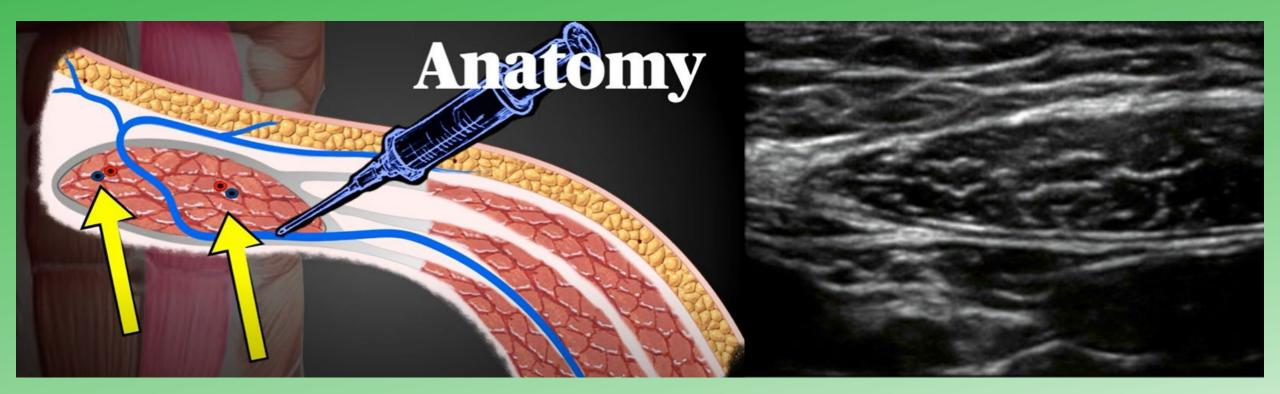

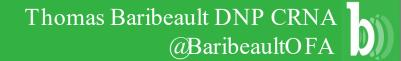



External Oblique Intercostal Nerve Block

- I. Like Subcostal TAP
 - A. Easier to Perform
 - B. Wider coverage
 - C. Catheter placement

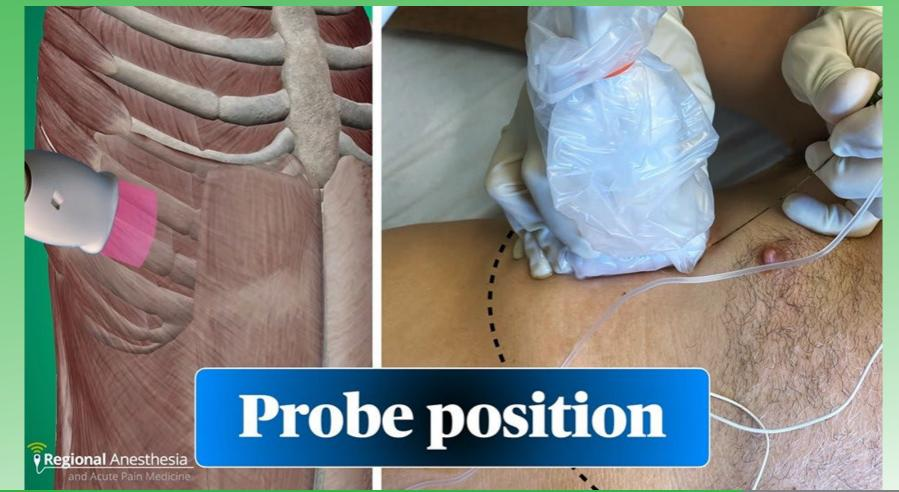

Thomas Baribeault DNP CRNA @BaribeaultOFA Baribeault

External Oblique Intercostal Nerve Block

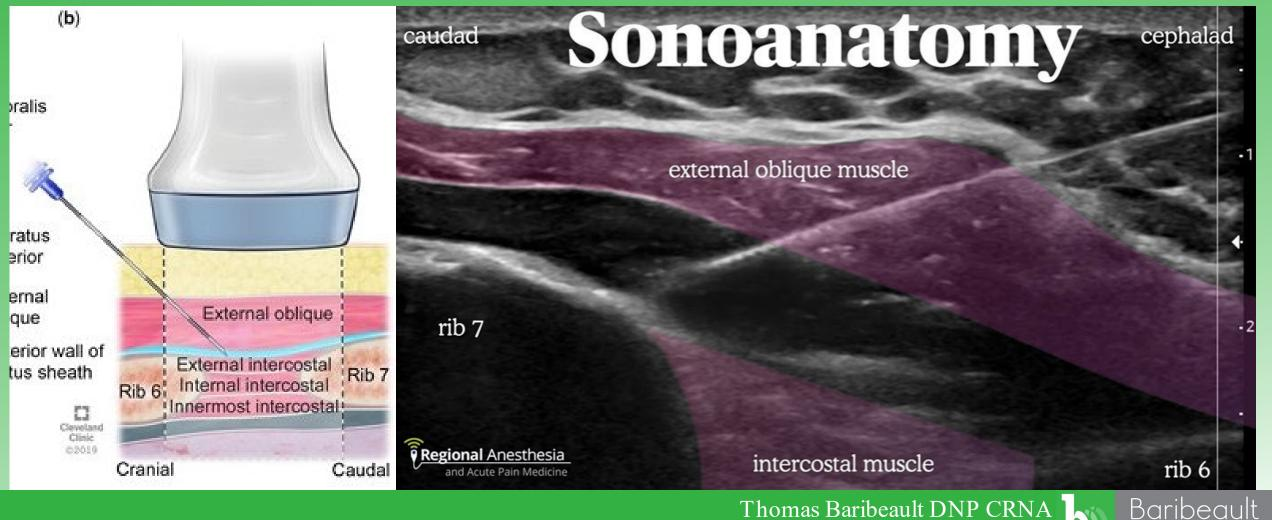

Thomas Baribeault DNP CRNA @BaribeaultOFA

Quadratus Lumborum

- I. Advantages
- II. Has potential for visceral pain coverage
- III. Wide area of distribution

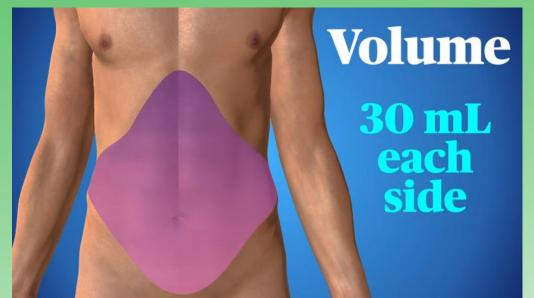

I. Disadvantages

- A. Intermediate difficulty block
 - i. Anatomy can be difficult to visualize
 - ii. Requires curvilinear probe
- B. Positioning
 - i. Patient required to be lateral or prone
- C. Deep block
 - i. Hematoma has been reported

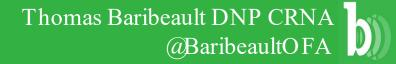



Quadratus Lumborum naming convention

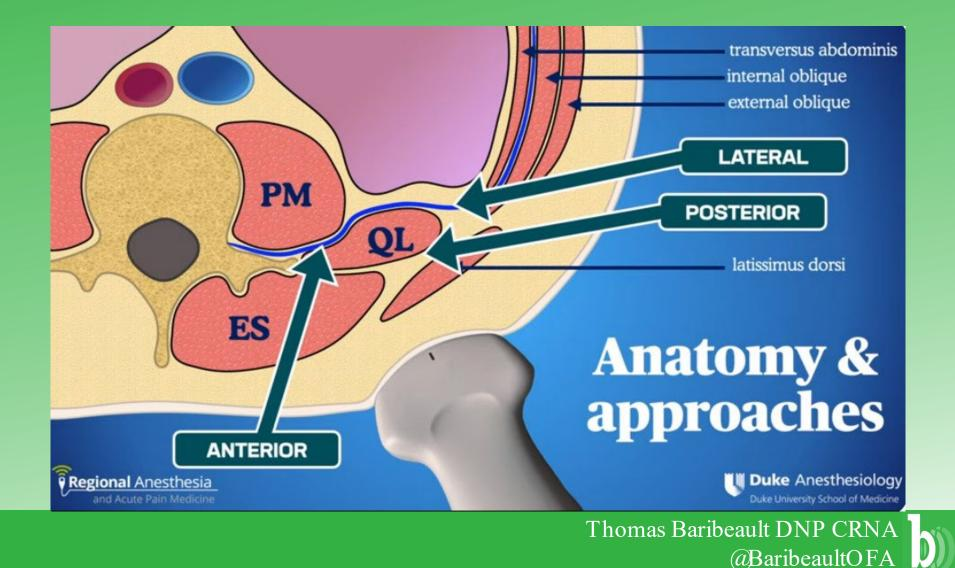



Quadratus Lumborum

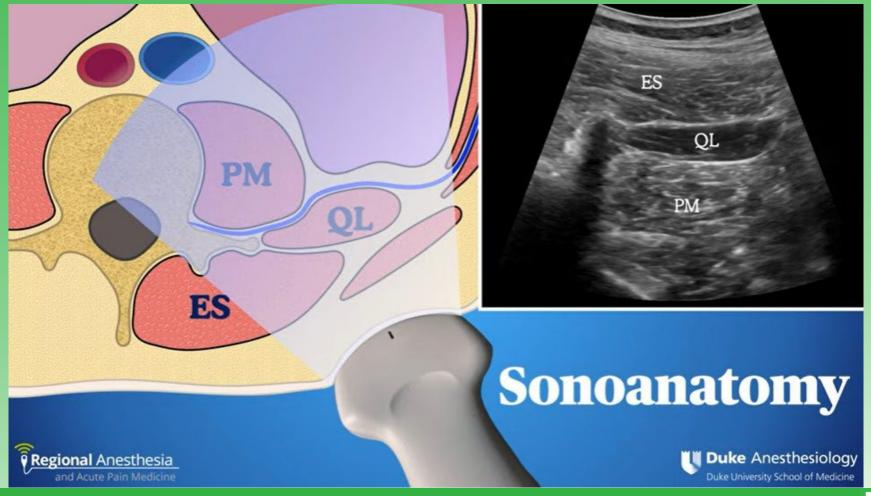

Thomas Baribeault DNP CRNA @BaribeaultOFA Baribeault

But Wait There's More

I. Fascial Plane Blocks for Orthopedics

- A. Clavopectoral Fascial Plane Block
- B. Fascia Iliaca Block
- C. PENG Peri-Scapular Nerve Group
- D. Ipack Interspace between the popliteal artery and capsule knee
- E. Local infiltration of the genicular nerves
- F. Popliteal plexus

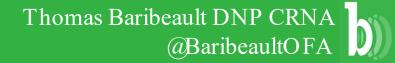



Local Anesthetics

I. Bupivacaine 0.25%

- A. Cheaper
- B. Lasts longer
- C. More prone to muscular weakness
- D. More cardio-toxic
- II. Ropivacaine 0.2%
 - A. Exact opposite
- III. Max dose
 - A. 3 mg/kgB. 1 ml/kg "safe dose"

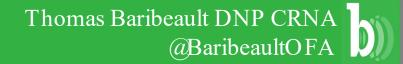



Adjunct

I. Decadron PF 5-10 mg

- A. Double block duration
- B. Possible neurotoxicity at high concentrations
- C. IN vs IV

II. Epinephrine 1:100,000-250:000

- A. Vasoconstriction
 - i. Reduces chance of LAST
 - ii. Detect vascular injection
- B. Prolongs block duration 6-8 hours

III. Neostigmine 500 mcg

A. May not work

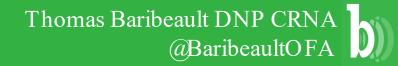



Adjuncts

- I. Dexmedetomidine 50-100 mcg
 - A. Also provides systemic analgesia
 - B. Can cause hypotension and/or sedation
- II. Clonidine 100 mcg
 - A. Also provides systemic analgesia
 - B. Can cause hypotension and/or sedation
- III. Magnesium 1-2 Gm
 - A. Appears to be safe alternative in patients with neuropathy

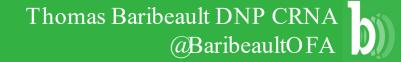



Adjuncts

- I. Midazolam
 - A. Neurotoxic
- II. Buprenorphine 0.3 mg
 - A. Mild benefit
 - B. Sedation
- III. Morphine PF 10 Mg
 - A. Mild benefit
 - B. N/V and sedation

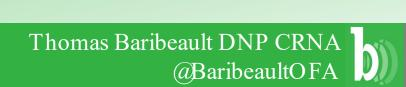



Adjuncts

I. All are off-label uses not approved by FDAII. Have literature to prove safety and effectivenessIII.Are commonly used in practice



